

# Isolated Splenic Hydatidosis

RAGHAVENDRA SAWARAPPA¹, ADITYA KANOI², MADHUMITA GUPTA³, ASHWIN PAI⁴, S I S KHADRI⁵

### **ABSTRACT**

A 27-year-old female presented with pain in the left hypochondrium for the past six months. An abdominal examination revealed mild splenomegaly. An abdominal ultrasonography showed two cystic lesions at the superior pole of the spleen. Contrast enhanced CT scan abdomen confirmed the USG findings, demonstrating splenomegaly with nonenhancing cystic lesions having internal septations and suspicious daughter cysts within it, strongly suggestive of hydatid cysts. On serological testing, the patient was positive for IgG Antibodies against Eccinococcus. Following Pneumococcal vaccination, splenectomy was performed taking precautions to prevent accidental rupture or spillage of contents into the peritoneum. The postoperative period was uneventful with the patient making a swift recovery. Histopathological examination revealed extensive necrosis within the cysts. In the midst of the necrotic material, hooklets were seen. These features were consistent with a diagnosis of an infected Hydatid cyst. It is of utmost importance that a correct preop diagnosis is made since all precautions must be taken to prevent dissemination or seeding of the surgical field. Death has been reported due to anaphylactic shock resulting from spillage during excision or biopsy. The most important factor in diagnosing splenic hydatid cyst is the awareness of its possibility.

Keywords: Hydatid cyst, Infected hydatid cyst, Nonspecific abdominal symptoms, Spleen, Zoonosis

# **CASE REPORT**

A 27-year-old female presented with complaints of pain in the left hypochondrium for the past six months. Pain was dull aching, continuous, without aggravating or relieving factors. No diurnal variations or associated fever reported. The patient belonged to a non-farming family, however, having a pet dog at home. Abdominal examination revealed mild splenomegaly. Laboratory tests, CBC, LFT & biochemistry were all within normal limits. Plain X-ray abdomen was unremarkable [Table/Fig-1].

An abdominal ultrasonography was carried out which showed two cystic lesions with multiple septations at the superior pole of the spleen. Contrast enhanced CT scan abdomen confirmed the USG findings [Table/Fig-2], demonstrating splenomegaly with non enhancing cystic lesions having internal septations and suspicious daughter cysts within it, strongly suggestive of hydatid cysts.

There was no involvement of liver or other abdominal organs. A chest X ray and CT brain failed to show any lung or brain involvement, respectively. On serological testing, the patient was positive for IgG Antibodies against *Eccinococcus*.

Following Pneumococcal vaccination, splenectomy was performed taking precautions to prevent accidental rupture or spillage of contents into the peritoneum. The postoperative period was uneventful with the patient making a swift recovery.

Histopathological examination revealed extensive necrosis with in the cysts [Table/Fig-3,4], with the cyst wall being infiltrated by

mononuclear inflammatory cells. In the midst of the necrotic material, hooklets were seen. No evidence of granuloma or malignant deposits was found. These features were consistent with a diagnosis of an infected Hydatid cyst.

# **DISCUSSION**

Hydatid disease (aka: echinococcosis), is a zoonosis that occurs primarily in sheep-grazing areas of the world, but is nevertheless common worldwide. Man is an accidental host in the life cycle of *Echinococcus granulosus*. Human infestation occurs due to ingestion of eggs. Larva liberated from eggs penetrates the bowel mucosa to enter the portal system thereby spreading to various organs [1]. Although Hydatid disease can affect any part of the body, the cysts are by and large found in the liver (55.6%) and lungs (30%) [2,3]. The incidence of splenic involvement by hydatid cysts in relation to the rest of the abdominal viscera is extremely low, constituting 0.5 to 4% of all cases of hydatidosis [4].

According to Gupta et al., cysts are found in the liver (55%-60%), lungs (30%), kidney (2.5%), heart (2.5%), bones (2%), muscles (1%), brain (0.5%) and spleen (1.5%) [4].

Cangiotti et al reported cases with rare localization of Hydatid cysts during a period of 18-years and in only 8 patients (14%), organs other than liver were involved of which one case was a Hydatid cyst of spleen [5].

Reviewing the reported incidences by different authors, it is clear that splenic hydatid disease is a rare entity.

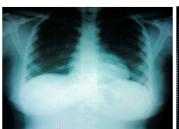

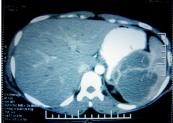

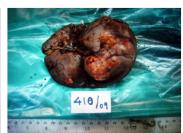

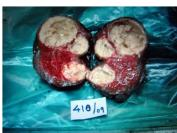

[Table/Fig-1]: Chest X-ray film showing a normal study [Table/Fig-2]: CECT abdomen showing splenic hydatid cysts (white arrows), liver being normal [Table/Fig-3]: Gross specimen of the spleen following its removal [Table/Fig-4]: Out section of the spleen revealing multiple cysts

The first clinical indication of the presence of hydatid disease of spleen frequently is an accidentally discovered splenomegaly [6]. Symptoms are few and nonspecific, consisting of a left hypochondrial mass, dull aching pain, dyspepsia, constipation (consequential to the cysts causing compression of the colon) and dyspnoea (as a result of the left diaphragm being pushed up). The likely complications can be infection, rupture in the abdominal cavity or fistulization to the colon. The major challenge in the diagnosis of splenic hydatidosis is in differentiating it from other splenic cystic lesions, such as epidermoid cyst, pseudocyst, abscess, hematoma, and cystic neoplasms of the spleen. Hydatidosis should always be suspected, particularly in endemic areas.

Definitive diagnosis is based on abdominal ultrasound and CT scan which have good sensitivity and specificity. Ultrasound is universally used for the diagnosis of Echinococcosis because of its availability, affordability, and accuracy. On ultrasound of abdomen, splenic hydatid cyst may present as a solitary unilocular or rarely multiple well defined anechoic spherical cystic lesions or may demonstrate an anechoic spherical cystic lesion with hyperechoic marginal calcification, as seen in this case. CT abdomen confirms the cystic lesion with or without daughter cysts within the spleen with attenuation value near that of water that does not enhance after intravenous contrast administration. It is more sensitive than ultrasonography in depicting subtle wall calcification. Various serological tests are being carried out for diagnosis, screening and postoperative follow-up for recurrence. These include hydatid immunoelectrophoresis, enzyme linked immunoabsorbent assay (ELISA), latex agglutination and indirect hemagglutination test.

Splenectomy has been the conventional treatment of choice for splenic hydatidosis. It is of utmost importance that a correct preop diagnosis is made since all precautions must be taken to prevent dissemination or seeding of the surgical field [7, 8]. Death has been reported due to anaphylactic shock resulting from spillage during excision or biopsy.

This case report, although an isolated event, demonstrates, what we think is the correct way to approach suspected hydatid disease of the spleen. The most important factor in diagnosing splenic hydatid cyst is the awareness of its possibility. By keeping an open mind, especially in endemic areas, a major catastrophe can be avoided.

# REFERENCES

- Sekar N, Madhavan KK, Yadav RV, Katara RN. Primary Retroperitoneal Hydatid cyst. A case report and review of literature. J PostGraduate Med. 1982; 28: 112-
- [2] Dziri C. Hydatid disease: Continuing serious public health problem. Introduction. World J Sura. 2001: 25: 1-3.
- McManus DP, Zhang W, Li J, et al. Echinococcosis. Lancet. 2003; 362:1295-
- Gupta A, Kakkar A, Chadda M, et al. A Primary intrapelvic Hydatid cyst presenting with foot drop and a gluteal swelling. British Journal Bone Joint Surgery. 1998; 808: 1037-8.
- Congiotti L, Mueisan P, Begni A, et al. Unusual localisation of hydatid disease. Giornale di Chiturgid. 1994; 15(3): 836.
- Davis CE, Montero JM, VanHorn CN. Large splenic cysts. Ann Surg. 1971; 173:
- Seymour I, Schwartz, Harold Ellis. Maingot's Abdominal Operations. Ninth edition. 1226.
- Seymour I, Schwartz, Harold Ellis. Maingot's Abdominal Operations. Tenth edition. 1534-45.

#### PARTICULARS OF CONTRIBUTORS:

- Faculty, Department of General Surgery, SSKM and IPGMER Hospital, Kolkata, India.
- Faculty, Department of General Surgery, SSKM and IPGMER Hospital, Kolkata, India. Faculty, Department of Plastic Surgery, SSKM and IPGMER Hospital, Kolkata, India.
- Faculty, Department of General Surgery, SSKM and IPGMER Hospital, Kolkata, India.
- Faculty, Department of General Surgery, Bangalore Medical College and Research Centre, Bangalore, India.

# NAME, ADDRESS, E-MAIL ID OF THE CORRESPONDING AUTHOR:

Dr. Aditva Kanoi.

2D Singhi Park, 48/3 Gariahat Road, Kolkata -700019, West Bengal, India.

Phone: +91 9830377341, Fax: +91 033 24617306

E-mail: aditya.kanoi@gmail.com

FINANCIAL OR OTHER COMPETING INTERESTS: None.

Date of Submission: Jul 30,2013 Date of Peer Review: Nov 30,2013 Date of Acceptance: Apr 19.2014 Date of Publishing: Jun 20, 2014